

Non paraneoblastic sign

Horner syndrome
Signs of spinal cord compression

opsoclonus myoclonus syndrome

introduction

Originally described in 1962 by kinsbourne

Clinical aspects

Symptom's cluster over days to weeks

Motore aspect of oms

triad

opsoclonus

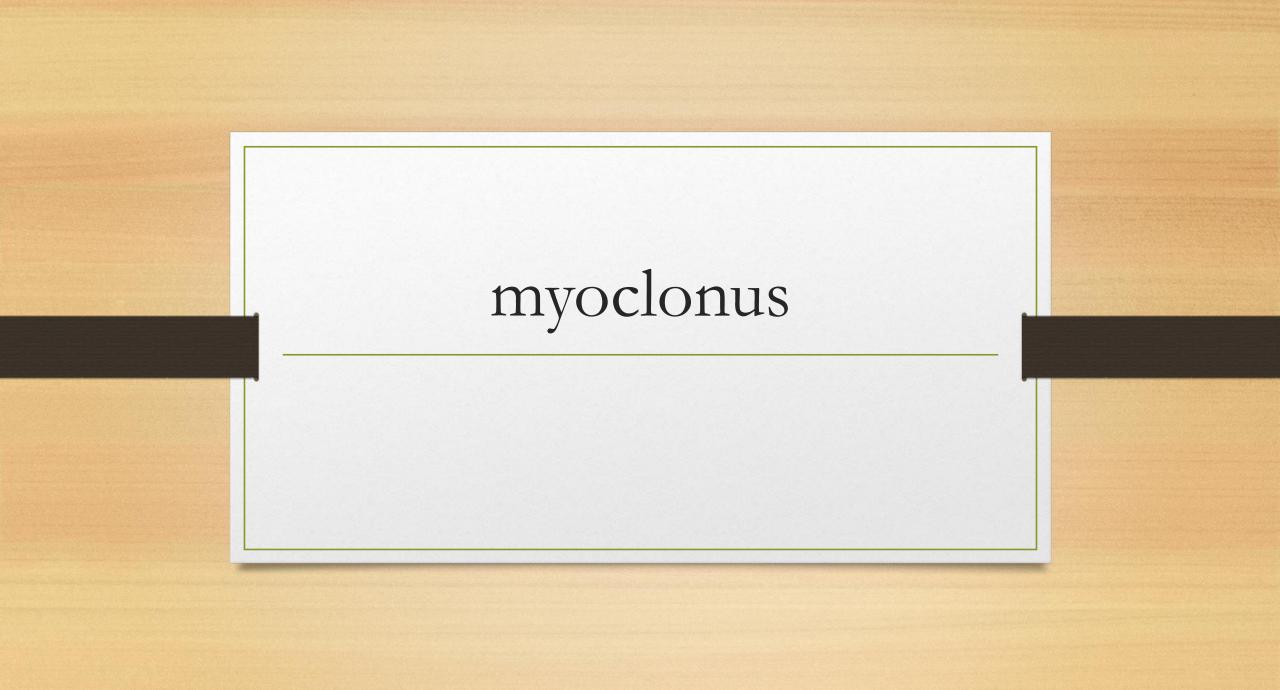

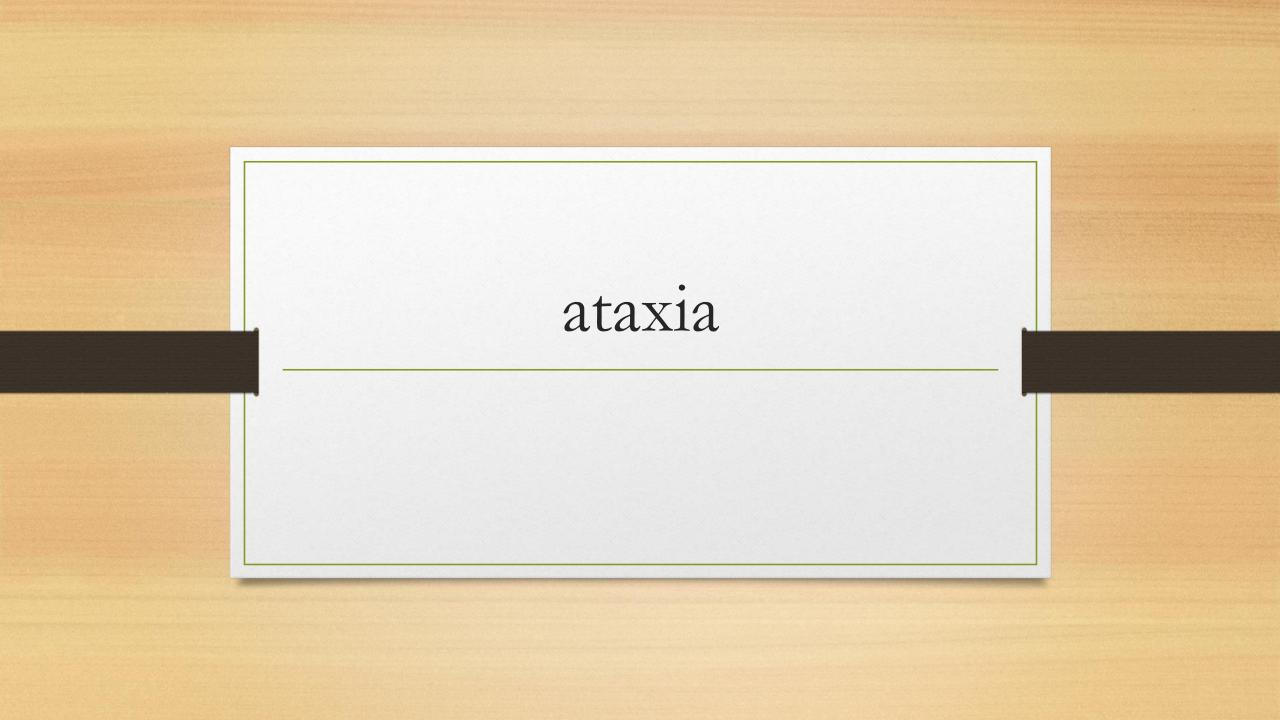

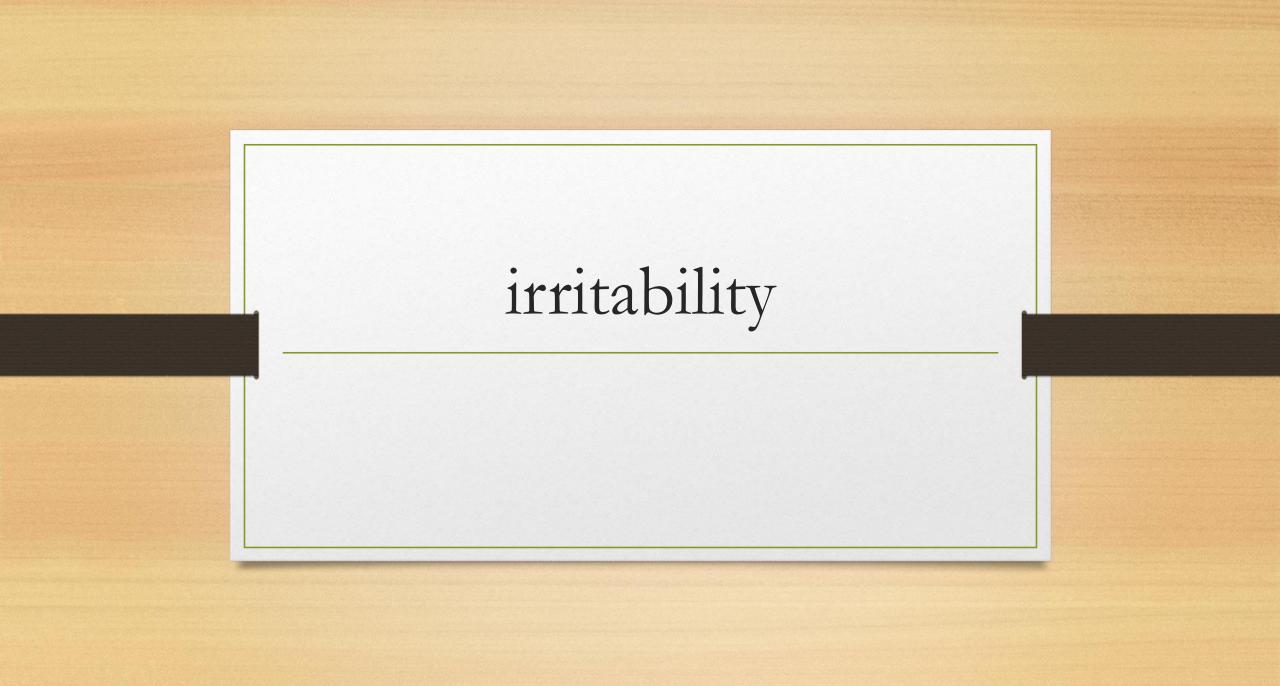

Fragmented sleep

Reduce total sleep

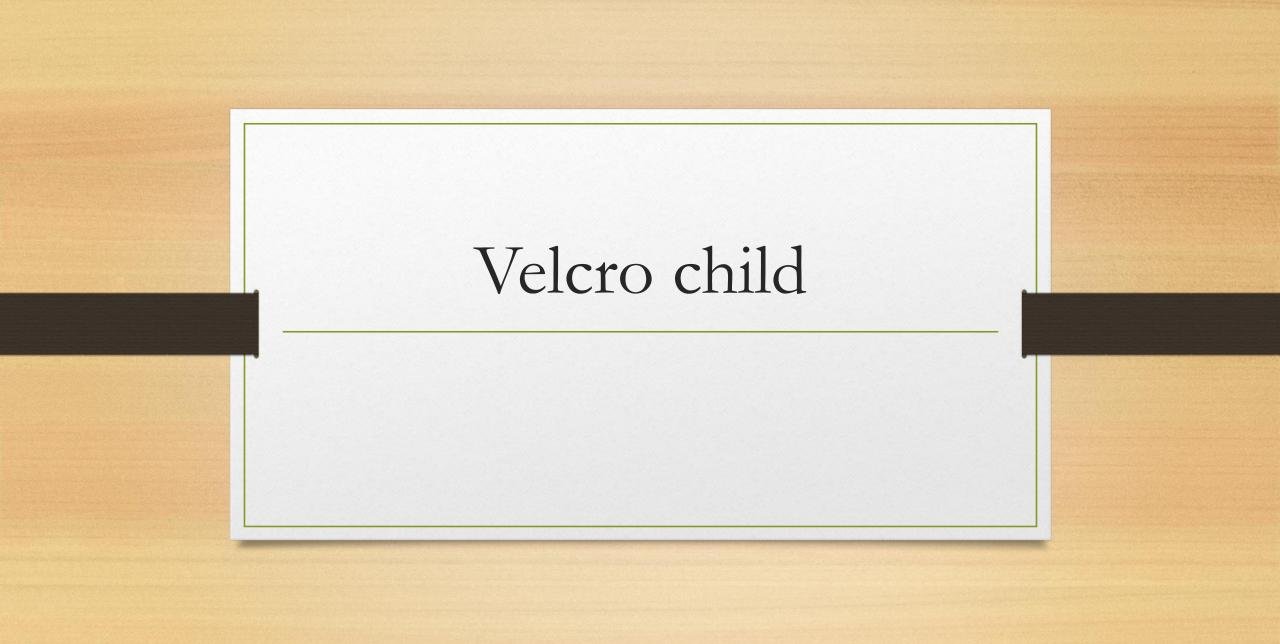

genetics

No dizygotic or monozygotic twins developed oms

Higher atuimmune incidence in parentes

etiology

50% neural creast tumors

When a tumor is not detected

2222222

infection

vaccine

